Lung X-Ray Venn Diagram

NAME: _____

Look at the image of the x-ray of healthy lungs and the lung x-ray of a patient with Tuberculosis. List how the two x-rays are similar in the center and how they are different on the two sides.



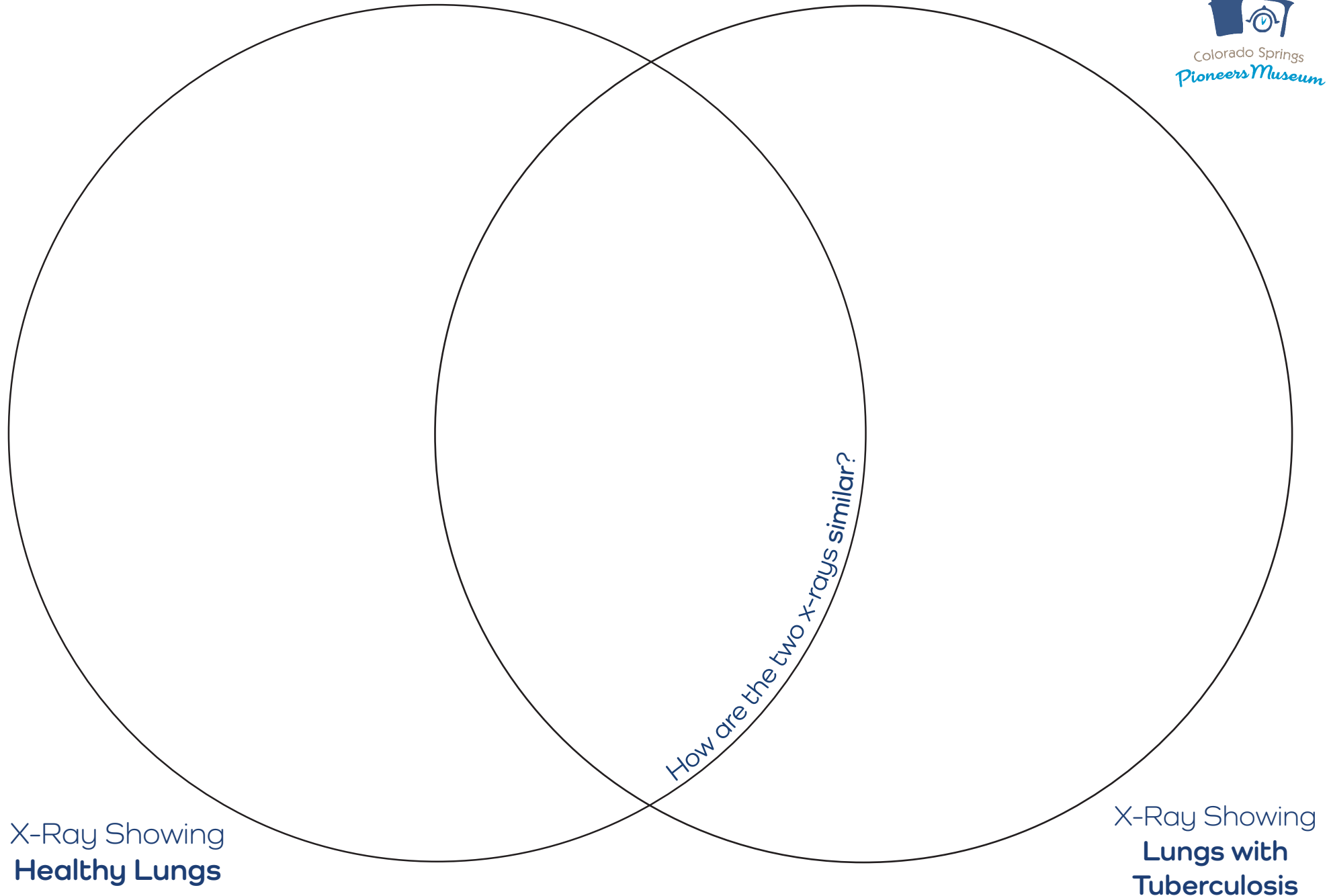

X-RAY OF HEALTHY LUNGS



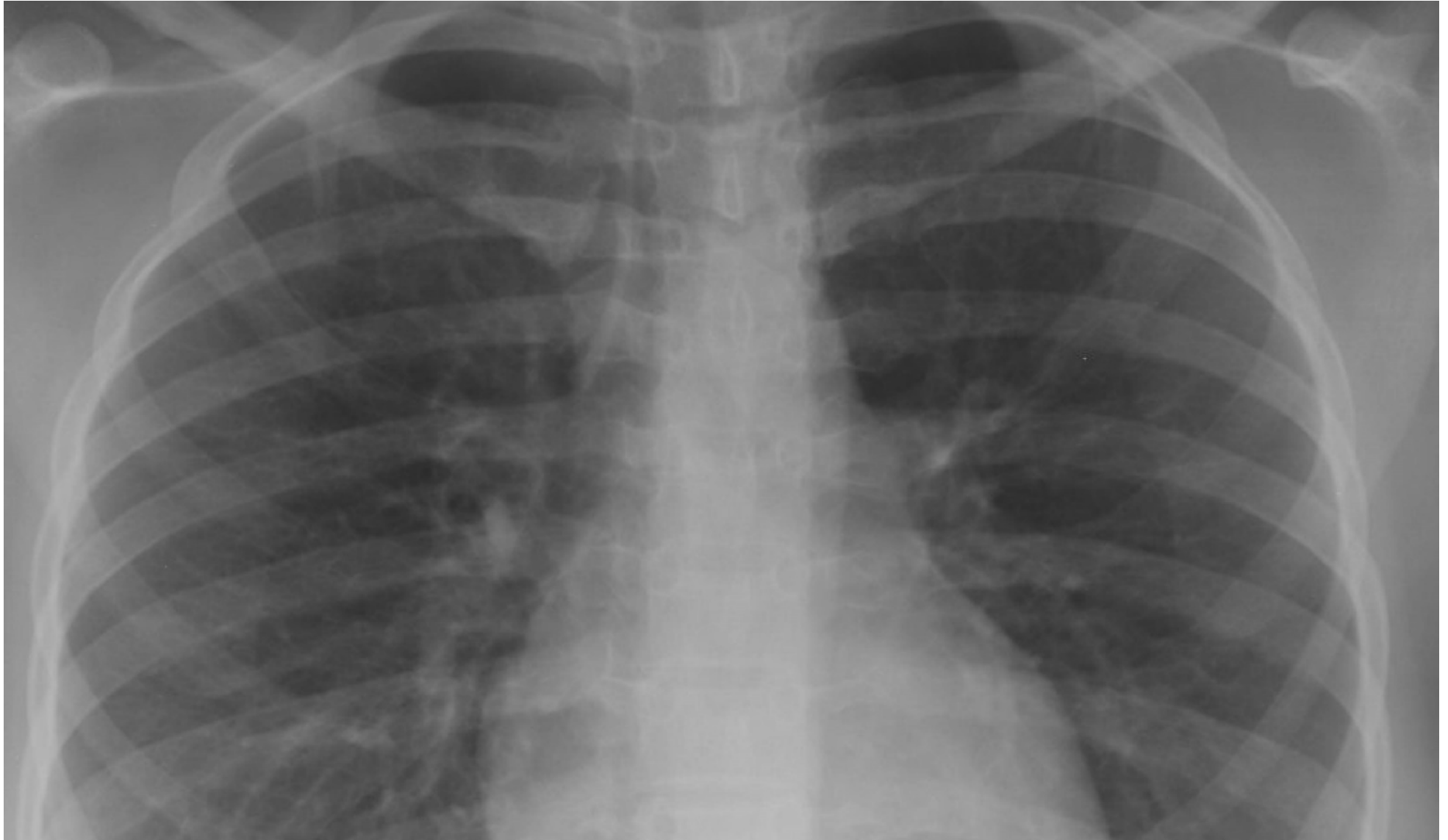

X-RAY OF LUNGS OF A PATIENT WITH TUBERCULOSIS

